

Module 6 LO2

Upper Limb: Arm

Dr. Lisa Brinn

lbrinn@fiu.edu

[Link for video recording](#)

2. Upper Limb Regions



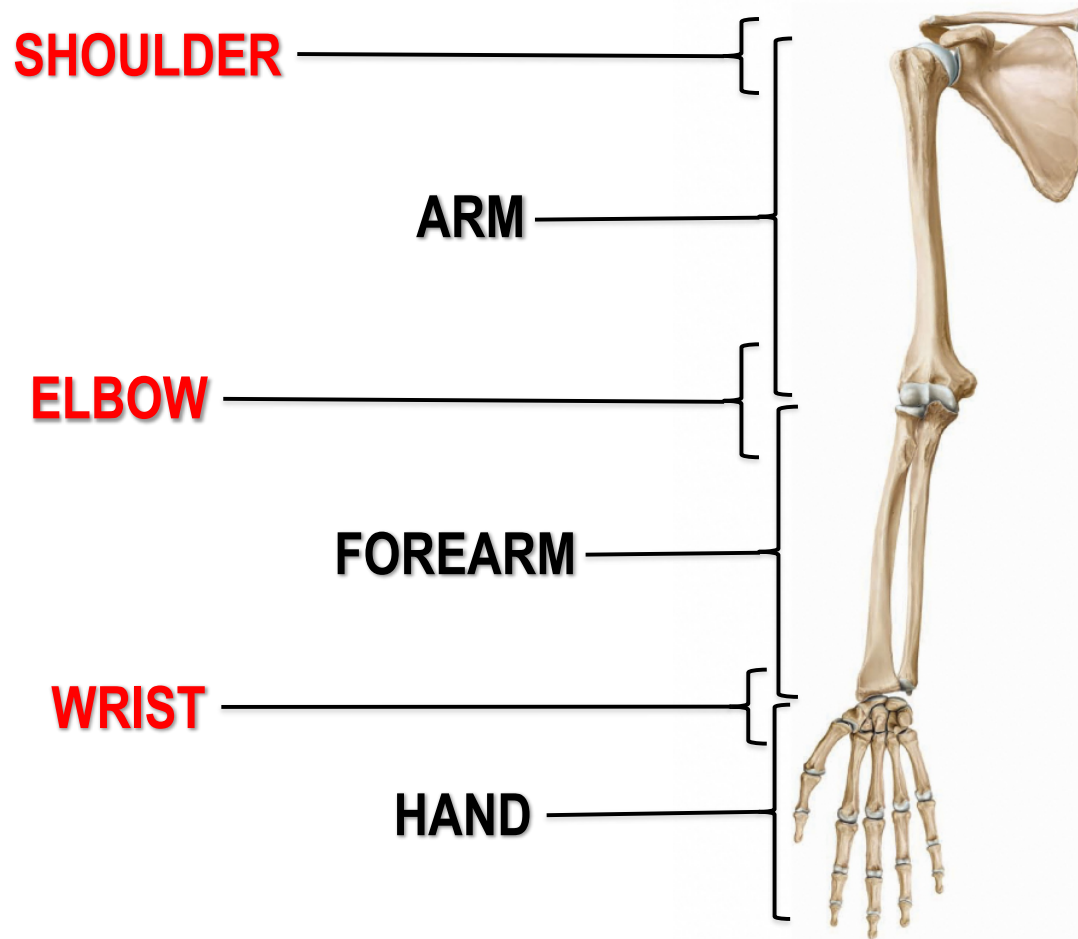

Upper Limb Bones

- The pectoral girdle
 - 1 Scapula
 - 1 Clavicle
- The free upper limb
 - 1 Humerus
 - 1 Ulna
 - 1 Radius
 - 8 Carpals
 - 19 Metacarpal and phalanges



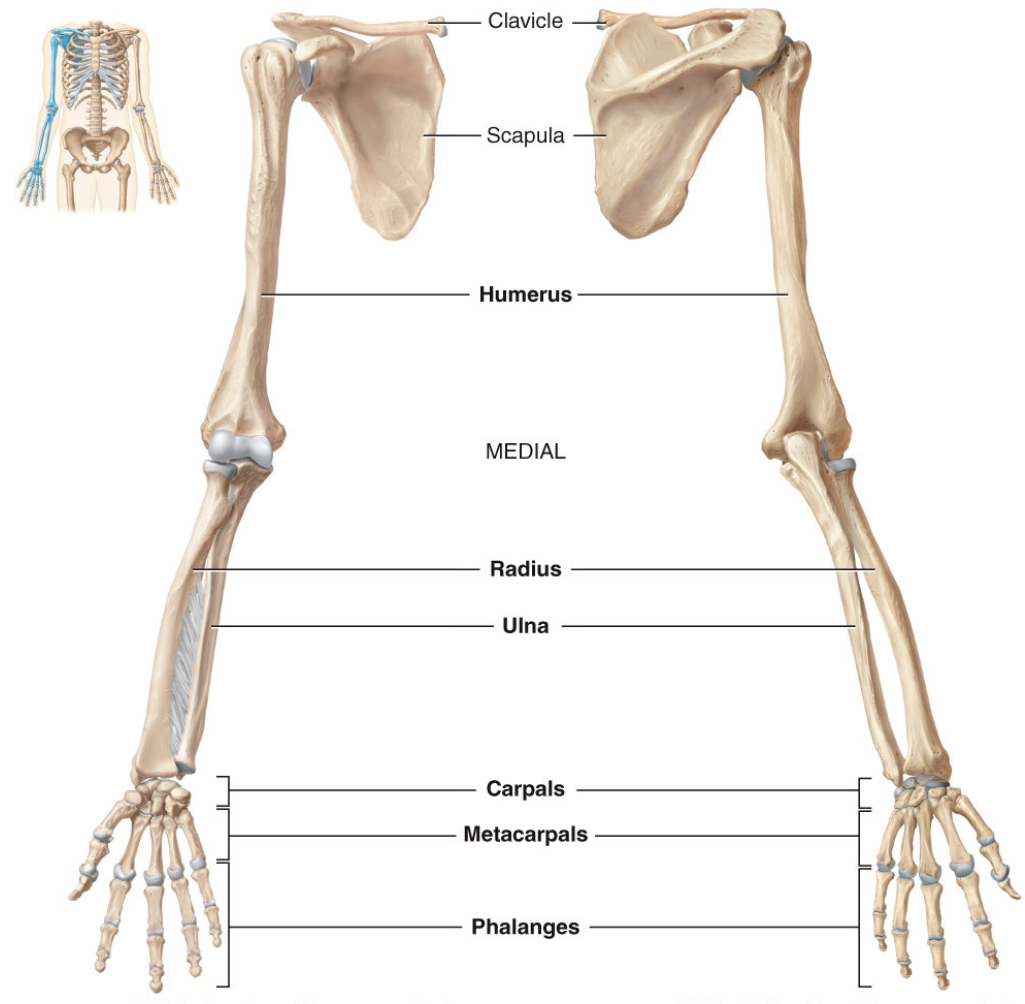

Upper Limb Articulating with Axial Skeleton



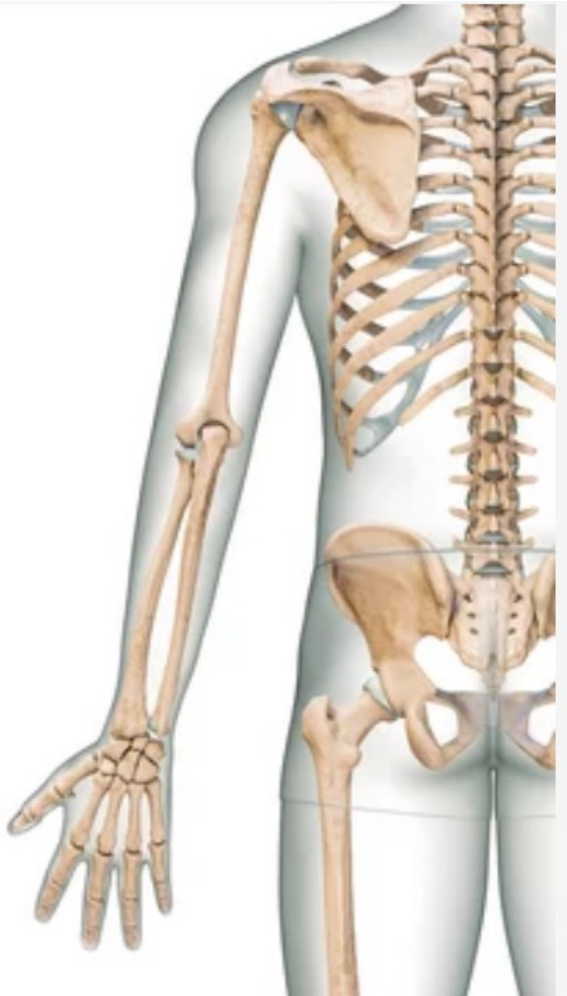

POSTERIOR



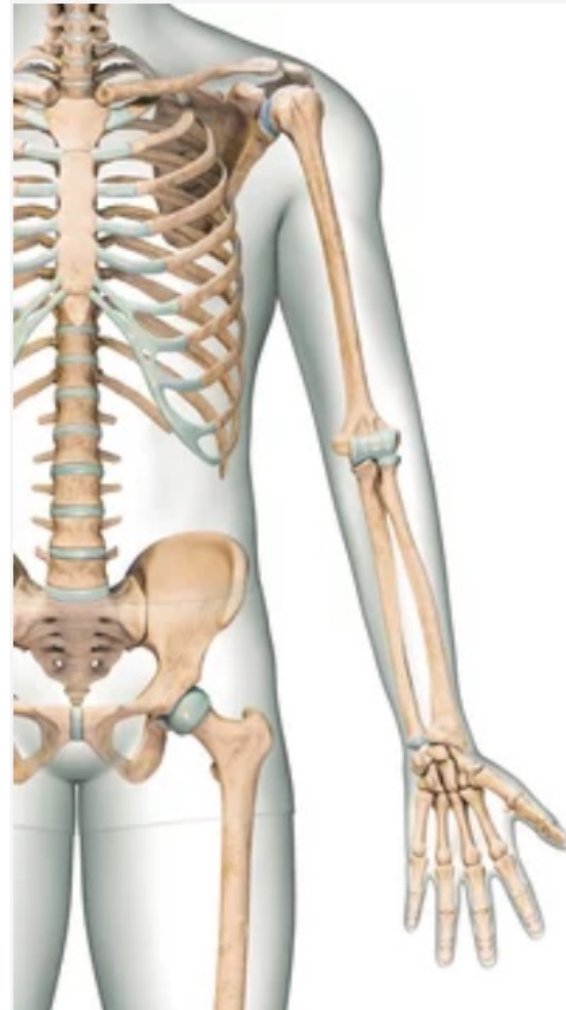

ANTERIOR

Humerus Articulating with Pectoral Girdle



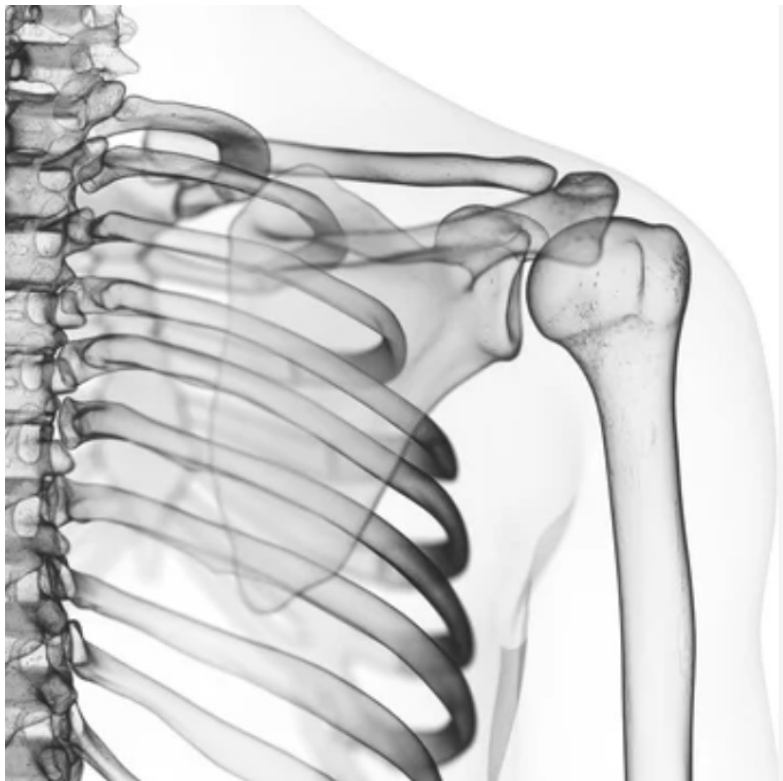

POSTERIOR

With permission freepik.com

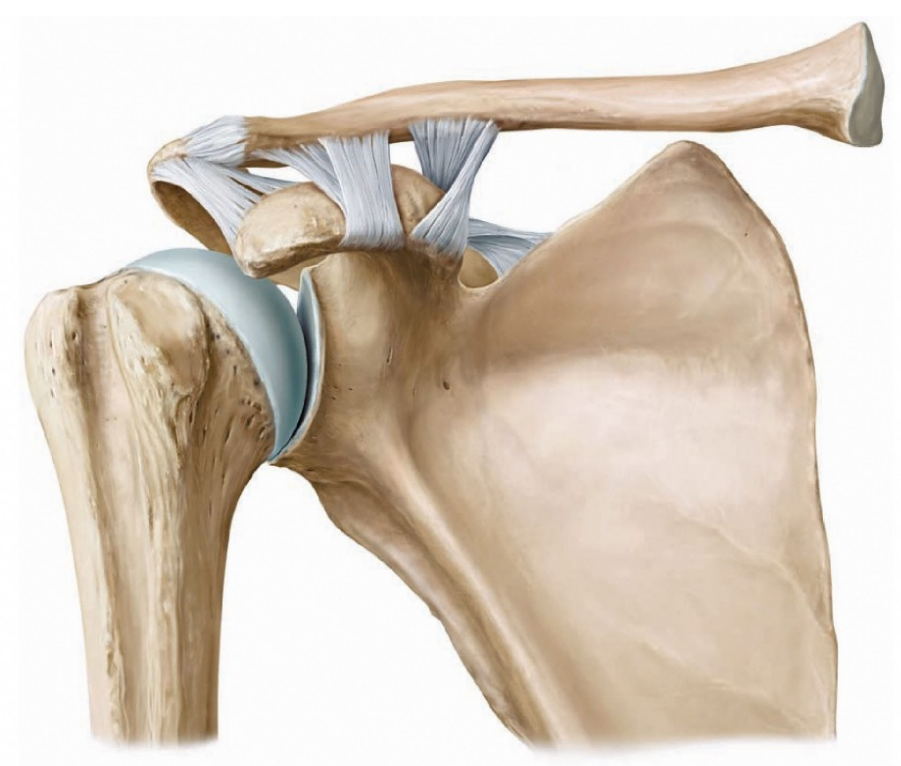

ANTERIOR

Arm



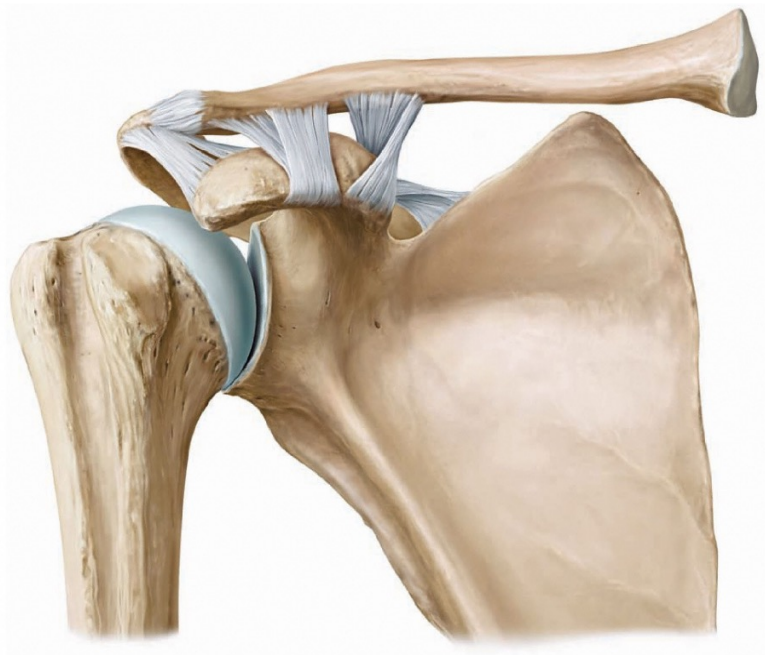

With permission freepik.com



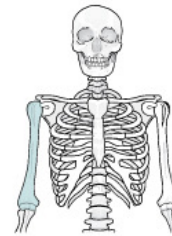

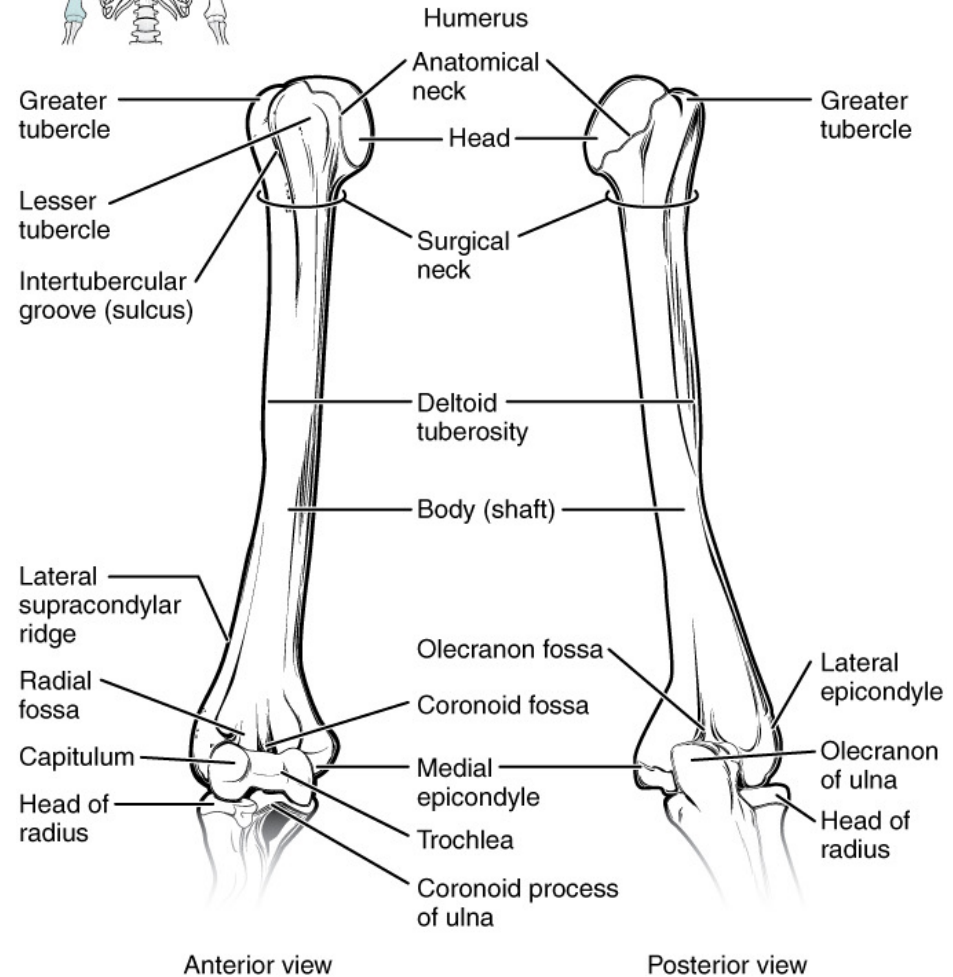

Humerus



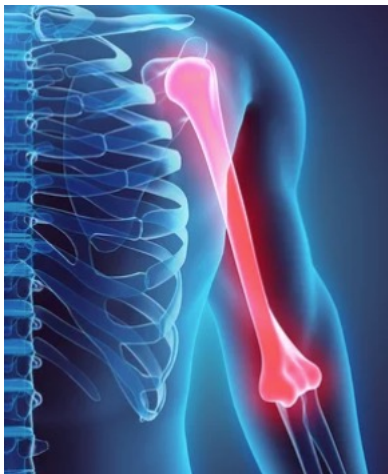

Anatomical neck

Greater tubercle

Head

Lesser tubercle

Anatomical neck

Deltoid tuberosity

Radial fossa

Lateral epicondyle

Capitulum

Coronoid fossa

Medial epicondyle

Trochlear

Olecranon fossa

Medial epicondyle

POSTERIOR

ANTERIOR

Humerus Proximal End



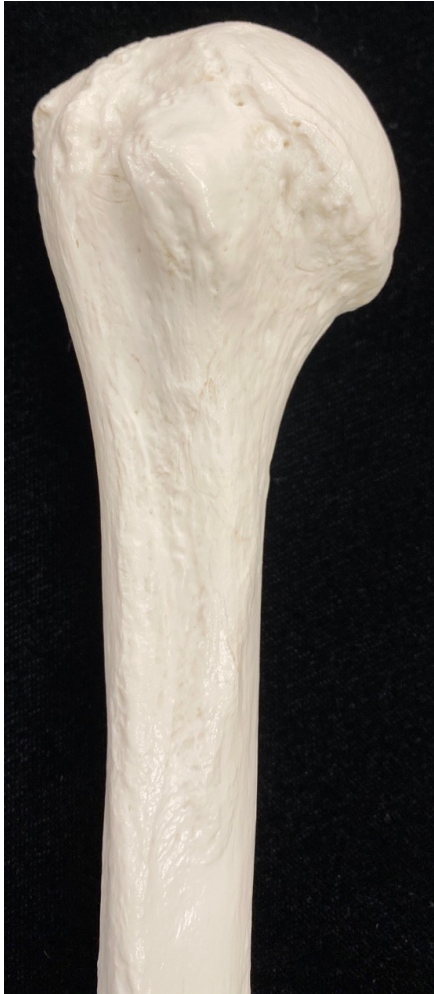

ANTERIOR



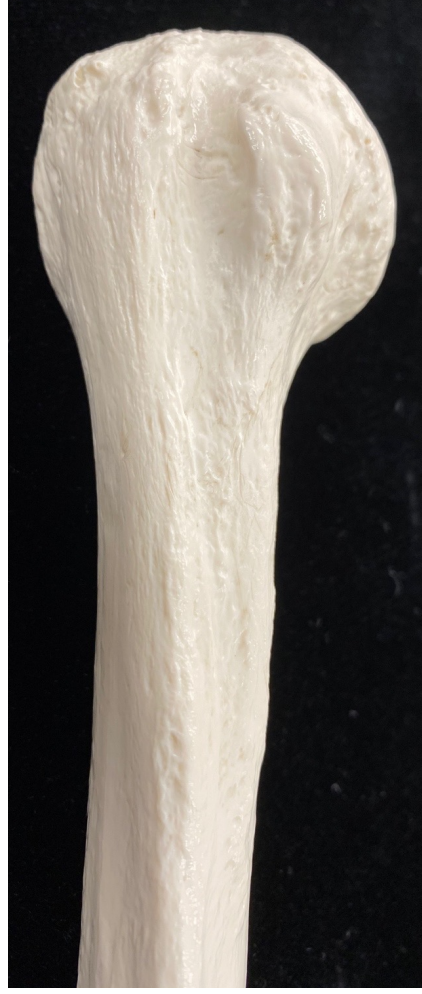

ANTEROLATERAL



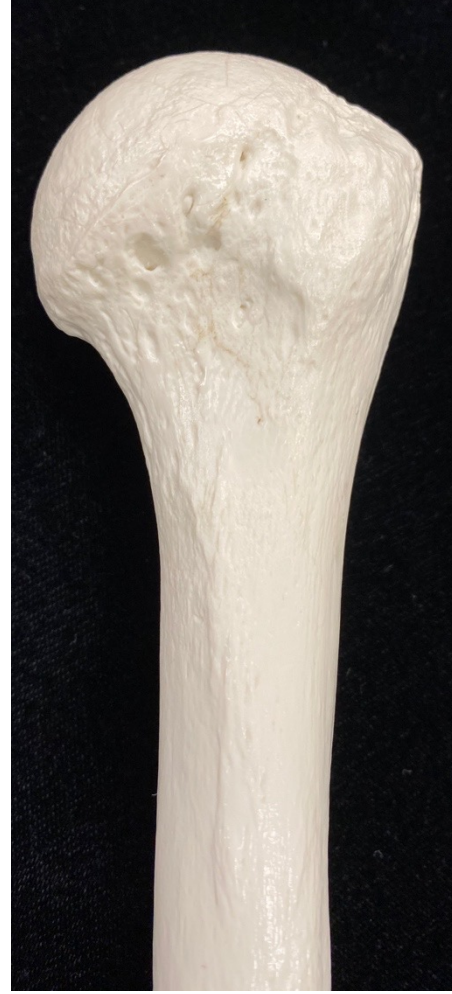

POSTERIOR



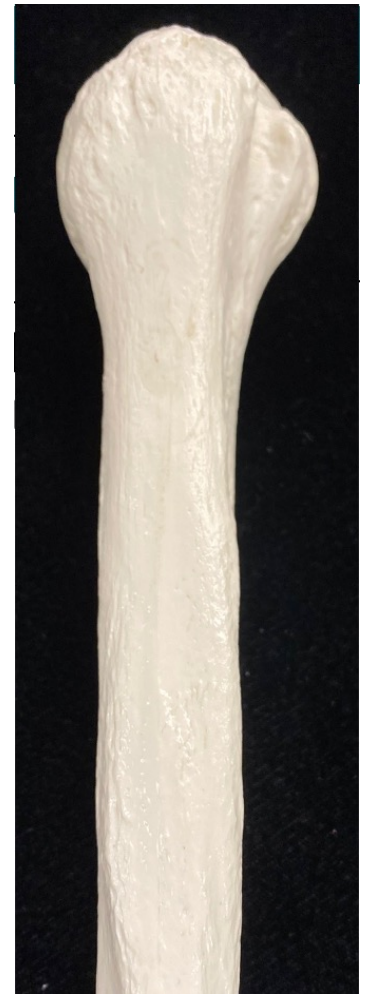

LATERAL

Humerus Distal End



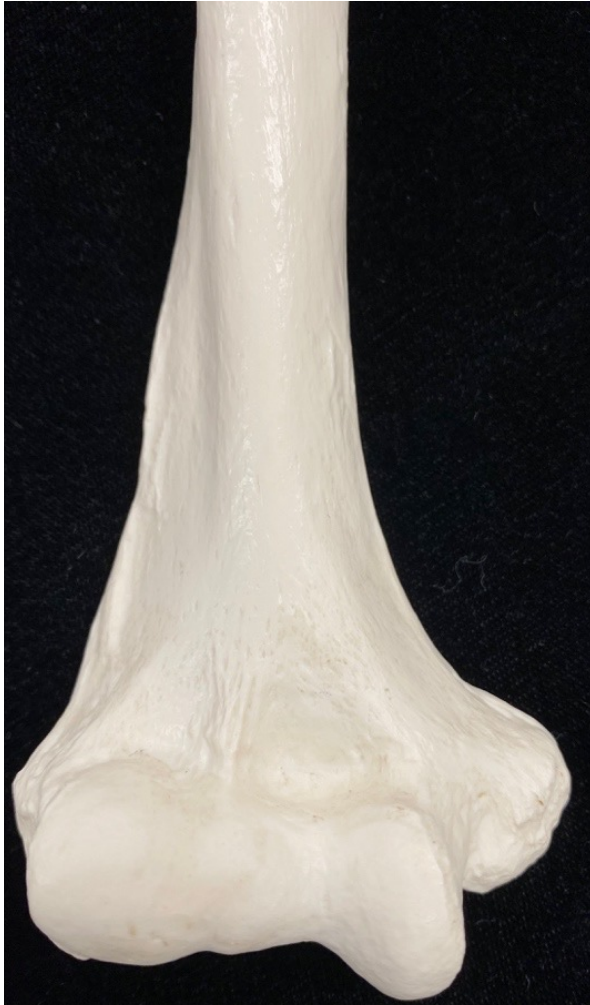

ANTERIOR



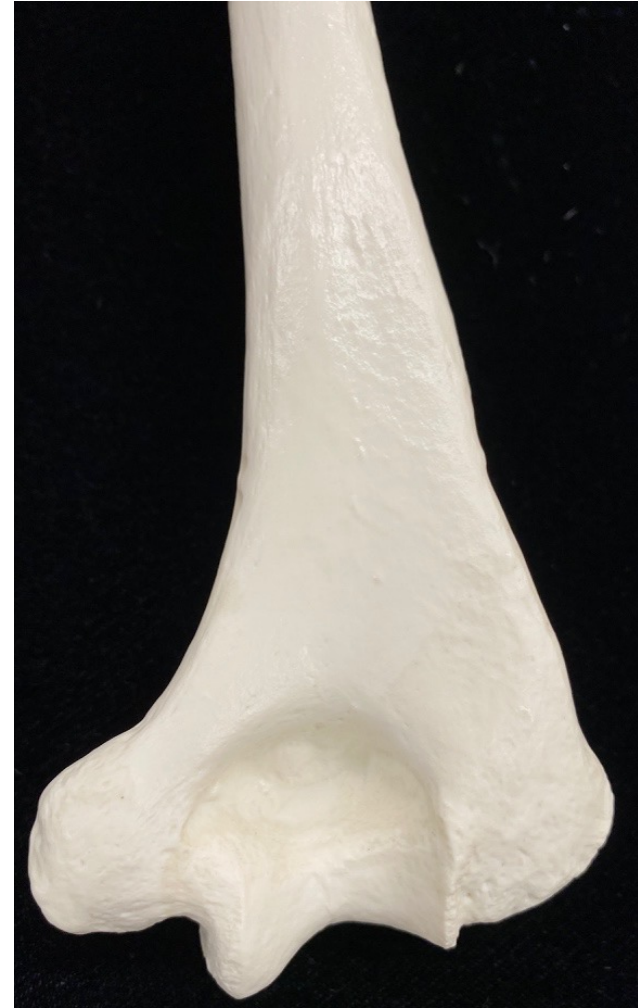

POSTERIOR